



Journal of

Clinical and Analytical Medicine

Vol: 7 Supplement 3 June 2016

Vol: 7 Supplement 3 June 2016

Confirmation of the Contribution of Radiological Imaging Methods in Diaphragmatic Pathologies

Sırzai EY, GURSOY S, YOLDAS B, YAZGAN S, USLUER O, ER M, UCJET A



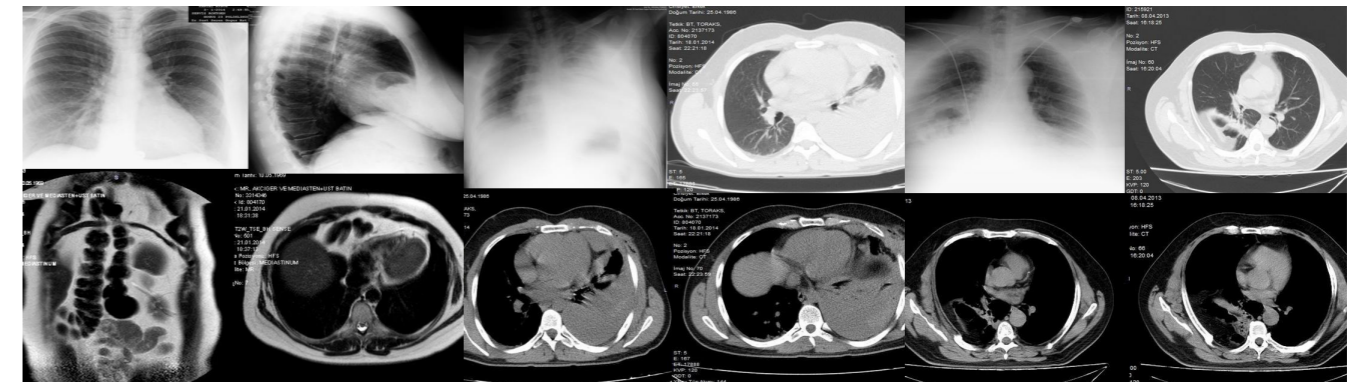

Contents;

- Comparison of Range of Motion After Total Knee Prosthesis According to Different Type of Prosthesis
- Wrong Antibiotic Prophylaxis in Surgical Practice in a Public Hospital
- Confirmation of the Contribution of Radiological Imaging Methods in Diaphragmatic Pathologies
- Are Prolactin Levels in Drug-Naive Schizophrenia Patients A Clinical Indicator?
- Breast Reconstruction Awareness Among Turkish University Students: A Cross-Sectional Study
- Efficiency of Problem-Based Learning in Medical Education: Views of Tutors and Students
- Primary Pulmonary Leiomyoma in a Male
- Anomalous Right Coronary Artery: A Rare Cause of Recurrent Syncopal Attacks
- Large Nabothian Cyst: Manifestation with Pelvic Organ Prolapse in a Nulliparous Patient
- Cleft Lip Nasal Deformity After Mucormycosis Infection: Case Report
- Progress Testing in Undergraduate Medical Education
- Endoscopic and Mucosal Healing in Crohn's Disease with Azathioprine

Journal of Clinical and Analytical Medicine

